

### Vascular lab report

Assessed by: Suleman Choudhury

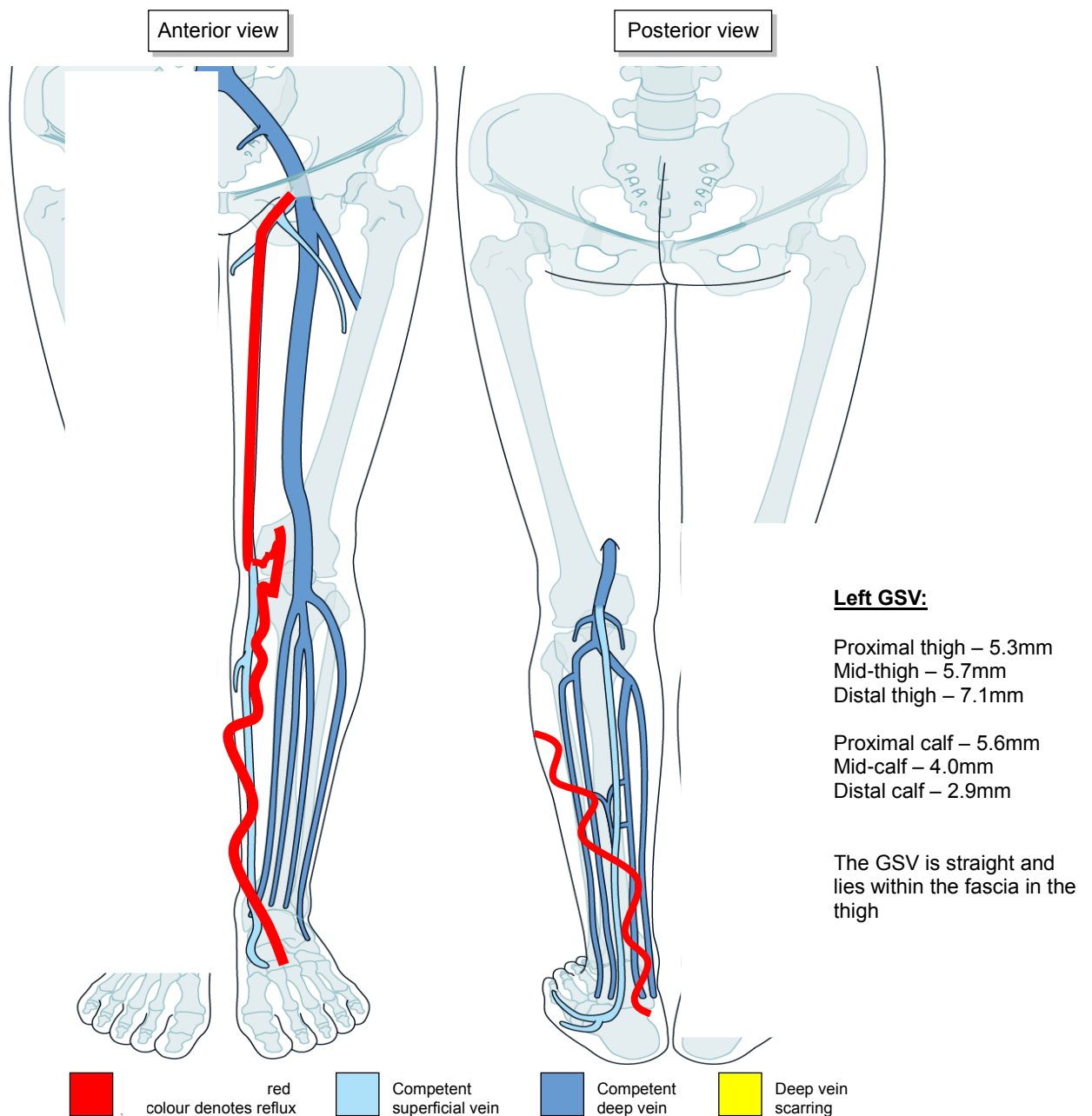

---

**US Doppler lower limb veins Lt:**

The Sapheno-Femoral Junction (SFJ) and Greater Saphenous vein (GSV) are patent and incompetent. The GSV fills a varicose vein (3.6mm) at the knee which refluxes into a deep vein. This deep vein then fills an incompetent perforator which gives rise to varices (6.1mm) on the medial and posterior aspect of the calf which course to the foot.

The Sapheno-Popliteal Junction (SPJ) and Short Saphenous vein (SSV) are patent and competent.

The Femoral, Popliteal, Gastrocnemius, Posterior Tibial and Peroneal veins are all patent and competent.

---

---